

# VersaWrap applied in recurrent cubital tunnel release

## Type of Injury

Recurrent cubital tunnel

## Patient

This patient is a 68-year-old male with a history of two previous cubital tunnel releases who presented with persistent symptoms related to ulnar nerve compression at the elbow.

## Treatment

Patient underwent repeat cubital tunnel release with submuscular transposition of the ulnar nerve. VersaWrap was used to wrap the ulnar nerve to reduce postoperative scarring.

## Result

In this case, the surgeon stated that VersaWrap protected the nerve from tethering to surrounding tissues. At six (6) weeks follow-up, the patient was improved with positive postoperative outcomes.



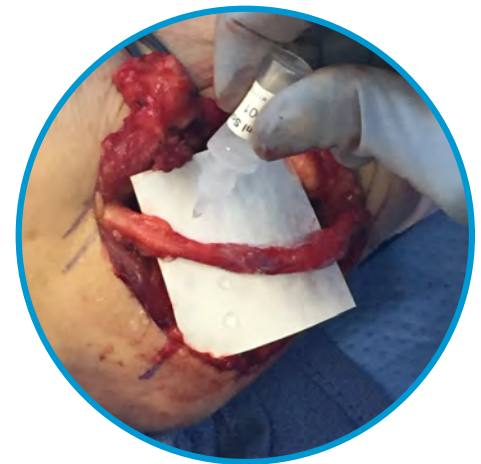

**Figure:** Application of VersaWrap® around ulnar nerve